

Effects of Thymoquinone Against D- Galactose and Aluminum Chloride Induced Testicular Dysfunction in Rats

Serkan Ali AKARSU^{1*}^(D), Gökhan Doğukan AKARSU²^(D), Aysun ÇETİN³^(D)

¹ Atatürk University, Veterinary Faculty, Reproduction and Artificial Insemination Department, Erzurum, Türkiye ² Yozgat Bozok University, Vocational School of Health Services, Pharmacy Services Department, Yozgat, Türkiye

³ Erciyes University, Medicine Faculty, Biochemistry Department, Kayseri, Türkiye

Serkan Ali AKARSU ORCID No: 0000-0003-4450-6540

Gökhan Doğukan AKARSU ORCID No: 0000-0002-6586-5748

Aysun ÇETİN ORCID No: 0000-0003-4959-7955

*Corresponding author: serkanaliakarsu@gmail.com

(Received: 03.05.2023, Accepted: 07.09.2023, Online Publication: 27.09.2023)

Keywords Alzheimer, AlCl ₃ +D- Galactose, Oxidative Stress, Rat, Sperm, Thymoquinone	Abstract: Alzheimer's disease affects all tissues negatively. In this study, it was aimed to determine the effects of TQ on testicular toxicity in rats with experimental Alzheimer's disease. In the study, 33 Wistar Albino rats weighing 190-230 gr were used. Rats were 11 rats in each group; were divided into 3 equal groups as control, ALZ and ALZ+TQ. The control group was given saline by IP route for 28 days daily. The ALZ group was given 60 mg/kg D-gal + 40 mg/kg AlCl ₃ IP for 28 days daily. The ALZ+TQ group was given 60 mg/kg D-gal + 40 mg/kg AlCl ₃ for 28 days by IP + 20 mg/kg TQ by oral gavage for last 14 days daily. According to the findings of our study, a decrease in SOD, CAT, GPx activity and GSH levels and an increase in MDA levels were determined in the ALZ group. In the ALZ+TQ group, while SOD, GPx, CAT activities and GSH levels increased, MDA levels decreased. There was a decrease in sperm motility and sperm density in the ALZ group, sperm motility, abnormal sperm rate and dead spermatozon rate improved. As a result, it was determined that the decrease in semen quality and increase in oxidative stress induced by AlCl ₂ +D-Gal were suppressed by TO, protecting the testicular tissue from oxidative damage
	result, it was determined that the decrease in semen quality and increase in oxidative stress induced by AlCl ₃ +D-Gal were suppressed by TQ, protecting the testicular tissue from oxidative damage and increasing semen quality.

Sıçanlarda D-Galaktoz ve Alüminyum Klorürün Neden Olduğu Testis Fonksiyon Bozukluğuna Karşı Timokinonun Etkileri

Anahtar

Kelimeler Alzheimer, AlCl3+D-Galaktoz, Oksidatif stres, Rat, Sperm, Timokinon **Öz:** Alzheimer hastalığı tüm dokuları olumsuz etkilemektedir. Bu çalışmada deneysel alzheimer hastalığı modeli oluşturulan ratlarda testis toksisitesi üzerine TQ etkileri belirlenmesi amaçlanmıştır. Çalışmada ağırlıkları 190-230 gr arasında değişen 33 adet Wistar Albino cinsi rat kullanıldı. Sıçanlar, her grupta 11 sıçan olmak üzere kontrol, ALZ ve ALZ+TQ olarak 3 eşit gruba ayrıldı. Kontrol grubuna, 28 gün boyunca IP yoluyla serum fizyolojik günlük olarak verildi. ALZ grubuna 28 gün boyunca günlük olarak 60 mg/kg D-gal+40 mg/kg AlCl₃ IP verildi. ALZ+TQ grubuna 28 gün 60 mg/kg D-gal +40 mg/kg AlCl₃ IP+20 mg/kg TQ son 14 gün oral sonda ile günlük olarak verildi. Çalışma bulgularına göre ALZ grubunda SOD, CAT, GPx aktivitesi ve GSH düzeylerinde azalma, MDA düzeylerinde ise artış saptanmıştır. ALZ+TQ grubunda SOD, GPx, CAT aktiviteleri ve GSH seviyeleri artarken MDA seviyeleri azaldı. ALZ grubunda sperm motilite ve sperm yoğunluğunda azalma, anormal sperm ve ölü canlı spermatozoa oranında artış olduğunu göstermiştir. ALZ+TQ tedavi grubunda sperm hareketliliği, anormal sperm oranı ve ölü sperm oranı düzeldi. Sonuç olarak, AlCl₃+D-Gal'in neden olduğu semen kalitesindeki azalma ve oksidatif stres artışının TQ tarafından baskılandığı, testis dokusunu oksidatif hasardan koruduğu ve semen kalitesini arttırdığı belirlendi.

1. INTRODUCTION

Alzheimer's disease is characterized by memory loss and behavioral disorders [1]. Aluminum chloride (AlCl₃) and D-galactose (D-Gal) are administred to create Alzheimer's disease model [2]. Aluminum (Al) is one of the most toxic of these heavy metals [3]. Al compounds are used in many medical applications, such as antacids, phosphate binders, buffered aspirins, and vaccines [4]. Recent animal and clinical studies have reported that Al causes neuropathological changes in the central nervous system [5]. Al can accumulate in the liver and kidneys, causing hepatorenal toxicity [6]. Al also has prooxidative, excitotoxic, immunogenic, proinflammatory, and mutagenic effects [7]. Oral Al exposure causes a decrease in glutathione peroxidase (GPx), catalase (CAT) activities, glutathione (GSH) levels and an increase in malondialdehyde (MDA) content in rats [8]. Considered as a systemic toxic substance, AlCl₃ accumulates in target organs including the testicles and causes dysfunction [9]. In another study, AlCl₃ causes a decrease in sperm motility and density in rats, and an increase in the ratio of dead live sperm and abnormal spermatozoa [10]. D-Gal can cause aging in tissues such as the brain, kidney, and liver [11]. Moreover, D-Gal induces oxidative stress by increasing lipid peroxidation [12]. In addition AlCl₃ and D-Gal administration causes oxidative damage in testicular tissue of rats [13].

Medicinal plants and phytochemicals are used against neurodegenerative diseases [14]. Herbal substances are used because of their therapeutic properties against various toxicants [15-17]. One of the bioactive components of the Nigella sativa plant, from which black seed oil is obtained, is thymoquinone (TQ) [18]. TQ is known as an antioxidant, anti-neoplastic and antiinflammatory agent [19]. In addition, TQ is one of the anti-cancer bioactive compounds [20]. TO protects the histopathological structure of the testis by preventing oxidative damage from experimentally induced testicular damage in male rats [21]. In another study, it was reported that it improved sperm motility, density, abnormal spermatozoa rate and dead spermatozoa rate in male rats with TQ varicocele [22]. Similarly, TQ regulated the pituitary testis axis, adjusted oxidant balance, decreased apoptosis and improved sperm quality in rats with lead toxicity [23]. In line with these data, the aim of this study was to determine the effect of TQ against AlCl₃+ D-Gal on testicular toxicity, which was applied to create an experimental Alzheimer's model in rats.

2. MATERIAL AND METHOD

2.1. Animals and Ethical Permission

All chemicals used in the study were obtained from Sigma Chemical Co. (St. Louis, MO) unless otherwise stated. Ethical permission was obtained from the Erciyes University Animal Experiments Local Ethics Committee for the study (Protocol no:23/037). Thirty three Wistar Albino rats weighing 190-230 g were used in the study. Rats were housed in standard laboratory conditions (25 ± 2 °C temperature, a relative humidity of %60±5 and, a 12-h

light-dark rhythm) throughout the study. Rats were fed commercial pellet feed ad libitum water throughout the study. Rats were divided into 3 groups: the control group, the ALZ group, and the ALZ+TQ group, with 11 rats in each group.

The control group received saline (0.9%) intraperitoneally (IP) daily for 28 days.

ALZ group received D-galactose at 60 mg/kg dose + AlCl₃ at 40mg/kg by IP daily for 28 days [24].

ALZ+TQ group received 60 mg/kg D-galactose + 40 mg/kg dose $AlCl_3$ by IP daily for 28 days + 20 mg/kg TQ by oral gavage for last 14 days daily [24].

After the end of the experimental phase, the rats were sacrificed under xylazine-ketamine anesthesia. The testicular tissue of each rat was removed and separated from the epididymis. Then, the cauda epididymis was taken into a petri dish containing 5 ml of saline and trimmed at 35°C. Trimmed semen was used for semen analysis [25].

2.2. Oxidative Stress Analysis

To determine the oxidant antioxidant status in testis tissue, SOD, CAT, GPx activities, GSH levels and MDA contents were analyzed. SOD activity was measured according to the Sun et al. [26] method. CAT activity was determined using Aebi's [27] method. GPx activity was determined by the method developed by Lawrence and Burk [28]. GSH levels were measured by the method of Sedlak and Lindsay [29]. Testicular tissue MDA content was measured by the method described by Goth [30].

2.3. Reproductive Parameters Analysis

Testicular tissues separated from the epididymis were weighed using a precision balance (Radwag PS 750 R2, Poland). Results are presented in mg [31]. A light microscope with a heating plate was used to evaluate sperm motility. A small amount of semen was dropped on the slide and covered with a coverslip. Motility estimates were calculated as % with the average of three different microscope fields [32].

For the rate of dead sperm and sperm abnormalities, $10 \ \mu$ L of eosin and nigrosin dye were dropped on $10 \ \mu$ L of semen and dried on a slide, mixed with a coverslip and smeared. 200 sperm cells were examined on each slide with a light microscope. Sperm cells whose heads were stained were considered dead [33, 34]. To determine the rate of dead spermatozoa for abnormalities in sperm cells, a total of 200 sperm cells were evaluated on the prepared slide and the abnormality rates were calculated as a percentage [35].

2.4. Statistical Analysis

Biochemical and spermatological data were analyzed by one-way ANOVA using the SPSS (version 26.0; Chicago, IL) program. Differences between groups were made using the Tukey multiple comparison test. Results were presented as mean \pm standard error (S.E.M). P<0.05 values and below were considered statistically significant.

3. RESULTS

3.1. Oxidant/Antioxidant Assessment

The oxidative stress results of the experimental groups were presented in Figure 1-5. The highest MDA levels was seen in the ALZ group. ALZ+TQ treatment group partially decreased MDA level (P<0.05). While GPx, CAT, SOD activity and GSH levels were generally highest in the control group, these parameters were found to decrease in the ALZ group. TQ treatment was found to improve these parameters.

3.2. Spermatological Evaluation

The epididymal sperm parameters of the rats in the experimental groups are presented in Table 1. Accordingly, while the highest total motility value was seen in the control group, a statistical difference was found between the other experimental groups (P<0.05). There was no difference between the groups in terms of epididymal semen density. While the rate of dead and abnormal sperm rate were found to be at the highest in the ALZ group, a statistically significant difference was observed between the other experimental groups (P<0.05). There was no difference between the groups in terms of testicular weight.

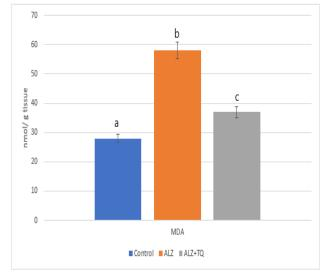

Figure 1. The malondialdehyde (MDA) levels results. Different superscript letters in the same column (a, b, c) indicate significant inter-group differences (p < 0.05)

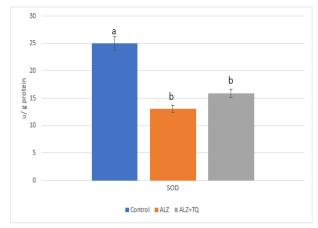

Figure 2. The superoxide dismutase (SOD) levels results. Different superscript letters in the same column (a, b) indicate significant intergroup differences (p < 0.05)

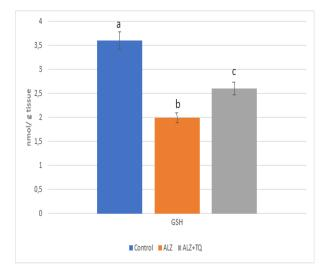

Figure 3. The glutathione (GSH) levels results. Different superscript letters in the same column (a, b) indicate significant inter-group differences (p < 0.05)

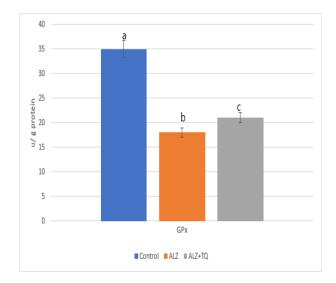

Figure 4. The glutathione peroxidase (GPx) levels results. Different superscript letters in the same column (a, b, c) indicate significant inter-group differences (p < 0.05)

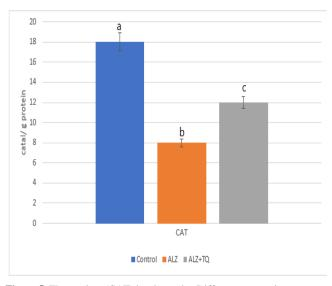

Figure 5. The catalase (CAT) levels results. Different superscript letters in the same column (a, b, c) indicate significant inter-group differences (p<0.05)

	Control	ALZ	ALZ+TQ
Total Motility (%)	81.92±3.30 ^a	52.66±15.51 ^b	59.41±3.13 ^b
Density (%)	78,25±8,30	74,50±8,21	71,42±3,99
Dead sperm rate%	15.42±1.83 ^a	22,58±2,57 ^b	19,08±2,42°
Abnormal sperm rate (%)	7,83±1,03ª	11,67±2,27 ^b	9,33±0,65°
Right testis weight (mg)	1459,66±63,14	1413,75±33,75	1419,92±50,74
Left testis weight (mg)	1435,58±63,25	1394,62±39,45	1383,67±57,45

Table 1. Sperm analysis results of the experimental groups

4. DISCUSSION AND CONCLUSION

Heavy metal pollution has significant adverse effects on the reproductive functions of both animals and humans [36-38]. Humans and animals are acutely or chronically exposed to heavy metals through food and water intake [39]. These toxic substances cause deterioration in endocrine mechanism and testicular functions [40]. D-Gal causes aging progression and nephropathy in the brain, kidney, and liver. It also induces oxidative stress by increasing lipid peroxidation [41]. In the present study, the effects of TQ on the changes caused by AlCl₃+D-Gal in the testicular tissue of rats, which were administried to create an experimental Alzheimer's model, were investigated.

Oxidative stress occurs when the balance between the antioxidant defense system and reactive oxygen species (ROS) is disrupted [42]. Oxidative stress at physiological limits is required for physiological interactions of sperm cells such as fertilization and sperm hyperactivation. However, excessive ROS induces lipid peroxidation [43]. Testis are one of the target organs for oxidative stress due to the high composition of polyunsaturated lipids in the [44]. membrane structure Antioxidant defense mechanisms protect mammalian germ cells against oxidative stress [45]. Enzymes such as SOD, CAT and GPx are the first defense mechanism against oxidative stress. GSH binds free radicals formed as a result of oxidative metabolism [46]. MDA is an important oxidant

parameter for testicles [47]. In previous studies, it has been stated that AlCl₃ weakens the antioxidant system in rats by increasing the MDA content [48, 49]. It is stated that D-Gal induces oxidative stress by increasing lipid peroxidation [11]. Presented study, the oxidant activity induced by AlCl₃+D-Gal was significantly reduced in the ALZ+TQ group. Parallel to this GSH level, CAT, GPx and SOD activity decreased. This confirms the TQ antioxidant property of this condition and exhibits lipid peroxidation-reducing antioxidant properties.

Environmental pollution adversely affects the structural and physiological integrity of the testicles and may cause infertility [36, 50]. Testicular oxidative stress is one of the main factors causing infertility [51]. It is reported that oxidative damage causes spermatozoal dysfunction [52]. It has been reported that Al-induced oxidative damage and A1 cross the blood-testis barrier, induce lipid peroxidation, damage the sperm membrane [53] and cause inactivation of antioxidant enzymes [54]. It has been reported that oxidative damage in spermatozoa plays an important role in the deterioration of sperm function and infertility [45]. AlCl₃ increases oxidative stress in testicular tissue and thus has a negative effect on testicular physiology and sperm parameters [8, 55]. It is stated that AlCl₃ reduces sperm motility and increases the rate of abnormal sperm [56]. Consistent with previous studies, AlCl₃ administration decreased spermatozoa motility, increased dead sperm ratio and abnormal spermatozoa ratio in our study. The reason for this may be that AlCl₃ crosses the blood testicular barrier and impairs sperm metabolism and also increases lipid peroxidation due to the increase of free radicals. It can also be shown in the deficiency in the antioxidant defense system, which is necessary for sperm functions.

As a result, AlCl₃+D-Gal administration in rats caused an increase in oxidative stress in testis tissue, and decrease in sperm quality. TQ treatment, strengthened the antioxidant defense system in the testis, partially prevented oxidative damage and improved sperm quality.

REFERENCES

- [1] Supnet C, Bezprozvanny I. Presenilins function in ER calcium leak and Alzheimer's disease pathogenesis. Cell calcium. 2011;50(3):303-9.
- [2] Zhang Y, Pi Z, Song F, Liu Z. Ginsenosides attenuate d-galactose-and AlCl3-inducedspatial memory impairment by restoring the dysfunction of the neurotransmitter systems in the rat model of Alzheimer's disease. Journal of ethnopharmacology. 2016;194:188-95.
- [3] Ahmed SA, Mohammed WI. Carvedilol induces the antiapoptotic proteins Nrf2 and Bcl2 and inhibits cellular apoptosis in aluminum-induced testicular toxicity in male Wistar rats. Biomedicine & Pharmacotherapy. 2021;139:111594.
- [4] Exley C. Does antiperspirant use increase the risk of aluminium-related disease, including Alzheimer's disease? Molecular Medicine Today. 1998;4(3):107-9.

- [5] Sood PK, Nahar U, Nehru B. Curcumin attenuates aluminum-induced oxidative stress and mitochondrial dysfunction in rat brain. Neurotoxicity research. 2011;20:351-61.
- [6] Tahari FZ, Lablack M, Hamadouche NA, Tahari Z, Aoues A. Protective effect of Haloxylon salicornicum on hepatic and renal functions of Wistar rats exposed to aluminium. African Journal of Biotechnology. 2016;15(9):293-302.
- [7] Klein J, Mold M, Mery L, Cottier M, Exley C. Aluminum content of human semen: Implications for semen quality. Reproductive Toxicology. 2014;50:43-8.
- [8] Güvenç M, Cellat M, Gökçek İ, Arkalı G, Uyar A, Tekeli İO, et al. Tyrosol prevents AlCl3 induced male reproductive damage by suppressing apoptosis and activating the Nrf-2/HO-1 pathway. Andrologia. 2020;52(2):e13499.
- [9] Guo C-H, Huang C-J, Chen S-T, Hsu G-SW. Serum and testicular testosterone and nitric oxide products in aluminum-treated mice. Environmental toxicology and pharmacology. 2001;10(1-2):53-60.
- [10] Türk E, Ozan Tekeli I, Özkan H, Uyar A, Cellat M, Kuzu M, et al. The protective effect of esculetin against aluminium chloride-induced reproductive toxicity in rats. Andrologia. 2021;53(2):e13930.
- [11] Huang C-C, Chiang W-D, Huang W-C, Huang C-Y, Hsu M-C, Lin W-T. Hepatoprotective effects of swimming exercise against D-galactose-induced senescence rat model. Evidence-Based Complementary and Alternative Medicine. 2013.
- [12] Hakimizadeh E, Hassanshahi J, Kaeidi A, Nematollahi MH, Taghipour Z, Rahmani M, et al. Ceftriaxone improves hepatorenal damages in mice subjected to D-galactose-induced aging. Life Sciences. 2020;258:118-9.
- [13] Mohamed NE-S, Abd El-Moneim AE. Ginkgo biloba extract alleviates oxidative stress and some neurotransmitters changes induced by aluminum chloride in rats. Nutrition. 2017;35:93-9.
- [14] Gezici S, Koçum D. Nörodejeneratif Hastalıkların Tedavisinde Nöroprotektif Ajan Olarak Tıbbi Bitkiler ve Fitokimyasallar. Türk Doğa ve Fen Dergisi. 2021;10(2):325-37.
- [15] Varisli B, Caglayan C, Kandemir F, Gür C, Bayav I, Genc A. The impact of Nrf2/HO-1, caspase-3/Bax/Bcl2 and ATF6 /IRE1/ PERK/ GRP78 signaling pathways in the ameliorative effects of morin against methotrexate-induced testicular toxicity in rats. Molecular Biology Reports. 2022;49(10).
- [16] Gür C, Kandemir O, Kandemir FM. Investigation of the effects of hesperidin administration on abamectin-induced testicular toxicity in rats through oxidative stress, endoplasmic reticulum stress, inflammation, apoptosis, autophagy, and JAK2/STAT3 pathways. Environmental Toxicology. 2022;37(3):401-12.
- [17] Gür C, Kandemir FM, Genç A. Bortezomib ile kalp hasarı oluşturulan ratlarda berberinin oksidatif ve nitrozatif stres üzerine etkisi. Türk Doğa ve Fen Dergisi. 2020;9(2):118-26.

- [18] Imran M, Rauf A, Khan IA, Shahbaz M, Qaisrani TB, Fatmawati S, et al. Thymoquinone: A novel strategy to combat cancer: A review. Biomedicine & Pharmacotherapy. 2018;106:390-402.
- [19] Ahmad N, Ahmad R, Al-Layly A, Al-Shawi H, Al-Ali A, Amir M, et al. Ultra-high-performance liquid chromatography-based identification and quantification of thymoquinone in Nigella sativa extract from different geographical regions. Pharmacognosy Magazine. 2018;14.
- [20] Ghosheh OA, Houdi AA, Crooks PA. High performance liquid chromatographic analysis of the pharmacologically active quinones and related compounds in the oil of the black seed (Nigella sativa L.). Journal of pharmaceutical and biomedical analysis. 1999;19(5):757-62.
- [21] Gökçe A, Oktar S, Koc A, Yonden Z. Protective effects of thymoquinone against methotrexateinduced testicular injury. Human & experimental toxicology. 2011;30(8):897-903.
- [22] Gür FM, Timurkaan S, Taskin E, Guven C, Gur HE, Senturk M, et al. Thymoquinone improves testicular damage and sperm quality in experimentally varicocele-induced adolescent rats. Andrologia. 2021;53(5):e14033.
- [23] Hassan E, El-Neweshy M, Hassan M, Noreldin A. Thymoquinone attenuates testicular and spermotoxicity following subchronic lead exposure in male rats: Possible mechanisms are involved. Life sciences. 2019;230:132-40.
- [24] Akarsu GD, Çetin A. The Effect of Thymoquinone on Oxidative Stress Parameters and Apolipoprotein E in Alzheimer Model in Rats. Dementia and Geriatric Cognitive Disorders. 2022;51(4):297-309.
- [25] Omur A, Kirbas A, Aksu E, Kandemir FM, Dorman E, Kaynar O, et al. Effects of antioxidant vitamins (A, D, E) and trace elements (Cu, Mn, Se, Zn) on some metabolic and reproductive profiles in dairy cows during transition period. Polish journal of veterinary sciences. 2016.
- [26] Sun Y, Oberley LW, Li Y. A simple method for clinical assay of superoxide dismutase. Clinical chemistry. 1988;34(3):497-500.
- [27] Aebi H. Catalase. Methods of enzymatic analysis. Elsevier; 1974. p. 673-84.
- [28] Lawrence RA, Burk RF. Glutathione peroxidase activity in selenium-deficient rat liver. Biochemical and biophysical research communications. 1976;71(4):952-8.
- [29] Sedlak J, Lindsay RH. Estimation of total, proteinbound, and nonprotein sulfhydryl groups in tissue with Ellman's reagent. Analytical biochemistry. 1968;25:192-205.
- [30] Goth L. A simple method for determination of serum catalase activity and revision of reference range. Clinica chimica acta. 1991;196(2-3):143-51.
- [31] Türk G, Ateşşahin A, Sönmez M, Çeribaşi AO, Yüce A. Improvement of cisplatin-induced injuries to sperm quality, the oxidant-antioxidant system, and the histologic structure of the rat testis by ellagic acid. Fertility and sterility. 2008;89(5):1474-81.
- [32] Aksu EH, Akman O, Özkaraca M, Ömür A, Ucar Ö. Effect of Maclura pomifera extract on cisplatin-

induced damages in reproductive system of male rats. Kafkas Univ Vet Fak Derg. 2015;21:397-403.

- [33] Tuncer SÇ, Akarsu SA, Küçükler S, Gür C, Kandemir FM. Effects of sinapic acid on lead acetate-induced oxidative stress, apoptosis and inflammation in testicular tissue. Environmental toxicology. 2023.
- [34] Bal R, Naziroğlu M, Türk G, Yilmaz Ö, Kuloğlu T, Etem E, et al. Insecticide imidacloprid induces morphological and DNA damage through oxidative toxicity on the reproductive organs of developing male rats. Cell biochemistry and function. 2012;30(6):492-9.
- [35] Aksu E, Akman O, Ömür A, Karakuş E, Can I, Kandemir F, et al. 3, 3 diindolylmethane leads to apoptosis, decreases sperm quality, affects blood estradiol 17 β and testosterone, oestrogen (α and β) and androgen receptor levels in the reproductive system in male rats. Andrologia. 2016;48(10):1155-65.
- [36] Akarsu SA, Türk G, Arkalı G, Çeribaşı AO, Yüce A. Changes in heavy metal levels, reproductive characteristics, oxidative stress markers and testicular apoptosis in rams raised around thermal power plant. Theriogenology. 2022;179:211-22.
- [37] Caglayan C, Demir Y, Kucukler S, Taslimi P, Kandemir FM, Gulçin İ. The effects of hesperidin on sodium arsenite-induced different organ toxicity in rats on metabolic enzymes as antidiabetic and anticholinergics potentials: A biochemical approach. Journal of food biochemistry. 2019;43(2):e12720.
- [38] Kandemir FM, Caglayan C, Darendelioğlu E, Küçükler S, İzol E, Kandemir Ö. Modulatory effects of carvacrol against cadmium-induced hepatotoxicity and nephrotoxicity by molecular targeting regulation. Life Sciences. 2021;277:119610.
- [39] Li S, Han B, Wu P, Yang Q, Wang X, Li J, et al. Effect of inorganic mercury exposure on reproductive system of male mice: Immunosuppression and fibrosis in testis. Environmental Toxicology. 2022;37(1):69-78.
- [40] PT Manfo F, A Nantia E, P Mathur P. Effect of environmental contaminants on mammalian testis. Current molecular pharmacology. 2014;7(2):119-35.
- [41] Radmehr V, Ahangarpour A, Khorsandi L, Omidi M. Protective Effects of Myricitrin and Vitamin E on Nephropathy of Aging Mice Model Induced By D-Galactose. Duzce Medical Journal. 2021;23(3):270-5.
- [42] Gülcin I. Antioxidant activity of food constituents: an overview. Archives of toxicology. 2012;86:345-91.
- [43] Aksu EH, Kandemir FM, Küçükler S. Ameliorative effect of hesperidin on streptozotocin-diabetes mellitus-induced testicular DNA damage and sperm quality degradation in Sprague–Dawley rats. Journal of Food Biochemistry. 2021;45(10):e13938.
- [44] Drasga RE, Einhorn LH, Williams SD, Patel DN, Stevens EE. Fertility after chemotherapy for testicular cancer. Journal of Clinical Oncology. 1983;1(3):179-83.

- [45] Çağlayan C, Taslimi P, Demir Y, Küçükler S, Kandemir FM, Gulcin I. The effects of zingerone against vancomycin-induced lung, liver, kidney and testis toxicity in rats: The behavior of some metabolic enzymes. Journal of biochemical and molecular toxicology. 2019;33(10):e22381.
- [46] El-Shenawy NS. Effects of insecticides fenitrothion, endosulfan and abamectin on antioxidant parameters of isolated rat hepatocytes. Toxicology in vitro. 2010;24(4):1148-57.
- [47] Belhan S, Özkaraca M, Kandemir FM, Gülyüz F, Yildirim S, Ömür AD, et al. Effectiveness of hesperidin on methotrexate-induced testicular toxicity in rats. Kafkas Üniversitesi Veteriner Fakültesi Dergisi. 2017;23(5).
- [48] Dera HA, Abushouk A. Protective effect of resveratrol against aluminium chloride (AlCl3) induced testicular damage in rats entails inhibition of intrinsic apoptotic pathway. Science of Advanced Materials. 2015;7(2):384-95.
- [49] Khalaf HA, Elsamanoudy AZ, Abo-Elkhair SM, Hassan FE, Mohie PM, Ghoneim FM. Endoplasmic reticulum stress and mitochondrial injury are critical molecular drivers of AlCl3-induced testicular and epididymal distortion and dysfunction: protective role of taurine. Histochemistry and Cell Biology. 2022;158(1):97-121.
- [50] Yilmaz O, Hikmet D. Ağır metallerin üreme sistemi üzerine etkileri. Yüzüncü Yıl Üniversitesi Veteriner Fakültesi Dergisi. 2013;24(2):91-4.
- [51] Kandemir FM, Caglayan C, Aksu EH, Yildirim S, Kucukler S, Gur C, et al. Protective effect of rutin on mercuric chloride-induced reproductive damage in male rats. Andrologia. 2020;52(3):e13524.
- [52] Küçükler S, Çomakli S, Özdemir S, Kandemir Fm. Ratlarda dosetaksel kaynaklı testis toksisitesi üzerine silimarinin etkileri: biyokimyasal, moleküler ve histopatolojik değerlendirme. F Ü Sağ Bil Vet Derg. 2020;34(1):13-21.
- [53] Khattab FKI, Khattab I. Histological and ultrastructural studies on the testis of rat after treatment with aluminium chloride. Aust J Basic Appl Sci. 2007;1(1):63-72.
- [54] Wagner H, Cheng JW, Ko EY. Role of reactive oxygen species in male infertility: An updated review of literature. Arab journal of urology. 2018;16(1):35-43.
- [55] Praveen K, Poonam S. Protective role of Tribulus terrestris on aluminium chloride-induced reproductive toxicity in the male laboratory mouse. International Journal of Pharmaceutical Sciences and Research (IJPSR). 2015;6(6):2395-405.
- [56] Alkhedaide A, Alshehri ZS, Sabry A, Abdel -Ghaffar T, Soliman MM, Attia H. Protective effect of grape seed extract against cadmium-induced testicular dysfunction. Molecular medicine reports. 2016;13(4):3101-9.